

## Case Report

# Benign epithelial inclusion consisting of squamous metaplasia and small glandular elements in regional lymph node of a patient with tongue cancer: a case report and literature review

Tessho Maruyama<sup>1,2</sup>, Toshiyuki Nakasone<sup>2</sup>, Masanao Saio<sup>3,4</sup>, Kazuhide Nishihara<sup>1,2</sup>, Akira Matayoshi<sup>2</sup>, Takahiro Goto<sup>2</sup>, Naoki Yoshimi<sup>3</sup>, Akira Arasaki<sup>1,2</sup>

<sup>1</sup>Department of Oral and Maxillofacial Functional Rehabilitation, Graduate School of Medicine, University of The Ryukyus, Nishihara, Okinawa, Japan; <sup>2</sup>Department of Oral and Maxillofacial Surgery, University Hospital of The Ryukyus, Nishihara, Okinawa, Japan; <sup>3</sup>Department of Pathology, University Hospital of The Ryukyus, Nishihara, Okinawa, Japan; <sup>4</sup>Department of Pathology and Oncology, Graduate School of Medicine, University of The Ryukyus, Nishihara, Okinawa, Japan

Received December 3, 2015; Accepted February 15, 2016; Epub March 1, 2016; Published March 15, 2016

**Abstract:** There are occasional reports of unexpected pathological findings during neck dissection, including benign inclusions (BIs) in cervical lymph nodes, comprising squamous epithelial, glandular, thyroid, neval and mesothelial cells. BIs can mimic regional lymph node metastases, therefore, pathological diagnosis is important. However, criteria for immunohistochemical diagnosis of BIs are not established. We report a 73-year-old woman with tongue cancer with squamous metaplasia and a glandular BI in a regional lymph node. Clinical and radiographic assessment of the lesion led to diagnosis of tongue squamous cell carcinoma (T3N2bM0, Stage IVa). The patient underwent right-side total neck dissection with wide local excision of the tongue tumor. All the lymph nodes in the dissection specimen were pathologically negative. In contrast, one BI in a level III lymph node was found incidentally. We could not diagnose this lesion clearly by routine pathological examination because of the lack of criteria for immunohistochemical diagnosis of BIs. To the best of our knowledge, BIs comprising squamous metaplasia and small glandular elements in the regional lymph nodes of patients with head and neck cancer have not been reported. We histologically predicted the lesion as BI, which was confirmed by additional immunohistochemical staining for cytokeratin 13 and 17. Clinicians should avoid misdiagnosis of metastases, which could lead to incorrect tumor staging and inadequate adjuvant therapy for patients with lymph node BIs. To distinguish BIs from metastases clearly, we recommend additional immunohistochemical staining for cytokeratin 13 and 17 in routinely stained sections of regional lymph nodes in patients with squamous cell carcinoma.

**Keywords:** Tongue cancer, benign inclusions, lymph node, metastasis, cytokeratin 13, cytokeratin 17

## Introduction

Benign inclusions (BIs) of lymph nodes were first described in 1897 by Ries [1] in a case of gynecological malignancy. Since then, BIs have been reported in lymph nodes in various regions of the body [2-6] (**Table 1**). The presence of five cell types has been demonstrated in cervical lymph nodes, that is, benign squamous cell, salivary gland tissue, thyroid tissue, neval cell, and mesothelial cell inclusions (**Table 1**). In cervical lymph nodes, salivary gland tissue and thyroid follicles have been widely reported

[2, 7-15]. In contrast, there are few case reports of squamous-cell type BIs in cervical lymph nodes. BIs can mimic regional lymph node metastases [6, 16, 17], therefore, pathological diagnosis is important to avoid misdiagnosis of metastases, which could lead to incorrect tumor staging and inadequate adjuvant therapy.

Here, we report the case of a 73-year-old woman with tongue cancer with BI consisting of squamous metaplasia and small glandular element in a regional lymph node. It was not pos-

## Benign epithelial inclusion in lymph node

**Table 1.** Benign inclusions in lymph nodes

| Type                      | Common site of nodes  |
|---------------------------|---|
| Squamous epithelium       | Cervical [26], Axillary [28] and peripancreatic [24]                |
| Salivary gland tissue     | Cervical [13] and Mediastinal [5]                                   |
| Thyroid follicles         | Cervical [7]  |
| Nevus cell                | Cervical [3], Axillary [2] and inguinal [41]                        |
| Mesothelial cells         | Cervical [4], Mediastinal [13], Pelvic [6] and retroperitoneal [26] |
| Breast tissue             | Axillary [36]   |
| Renal tubular epithelium  | Perinephric hilar [42]  |
| Decidual tissue           | Pelvic [43]   |
| Müllerian-type epithelium | Pelvic [44] and paraaortic [44]                                     |
| Gland tissue              | Pelvic [45]   |
| Colonic glands            | Mesenteric [13]   |



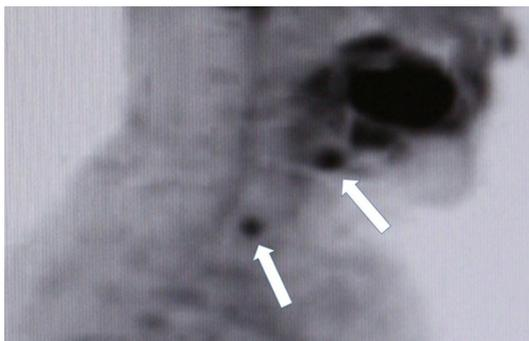

**Figure 1.** Fluorine-18 2-fluoro-2-deoxy-d-glucose positron emission tomography (FDG-PET)/computed tomography revealed positive lymph nodes at levels I and IV (arrows). In contrast, the level III lymph node was negative on FDG-PET.

**Table 2.** Panel of antibodies with benign inclusion and SCC

| Antigen | BI    | SCC     |
|---------|-------|---------|
| CK17    | (-)   | (+)     |
| CK10    | (-)   | (-)     |
| CK10/13 | (+)   | (-)     |
| Ki-67   | 2%-3% | 20%-30% |
| CAM 5.2 | (+)   | (-)     |
| p63     | (+)   | (+)     |

sible to evaluate and diagnose this lesion clearly by routine pathological examination, because criteria for immunohistochemical diagnosis of BI have not yet been established.

### Case report

Written informed consent was obtained from the patient for publication of this case report.

A 73-year-old woman was referred to our hospital for further evaluation of a tongue mass. She had a 1-month history of pain involving the right lateral edge of the tongue. Physical examination revealed an elastic, hard, 46 × 22-mm mass of the right tongue. There was some palpable lymphadenopathy at levels I, III and IV of the head and neck area. Her past medical history was unremarkable.

She had no history of smoking and alcohol consumption. Physical examination, ultrasonography (US), and contrast-enhanced computed tomography (CT) showed three enlarged, mobile and non-tender right cervical lymph nodes at levels I, III and IV, with a 42 × 28-mm enhancing mass in the right edge of the tongue. Whole-body fluorine-18 2-fluoro-2-deoxy-D-glucose positron emission tomography (FDG-PET) was positive for metastatic lesions at levels I and IV in the right cervical lymph nodes. In contrast, the level III lymph node was negative on FDG-PET (**Figure 1**). Biopsy of the lateral edge of the tongue showed squamous cell carcinoma (SCC). According to radiographic and clinical assessment, we diagnosed tongue SCC (T3N-2aM0, Stage IVa) (UICC TNM classification 7th edition, 2009).

The patient underwent right-side total neck dissection with wide local excision of the tongue tumor, and reconstruction with a rectus abdominis musculocutaneous flap. All 54 excised lymph nodes were numbered at each level on the anatomical map of the neck to coincide with the original position on contrast-enhanced CT, US, and FDG-PET/CT according to the method of Matsubara et al. [18]. All of the lymph

## Benign epithelial inclusion in lymph node



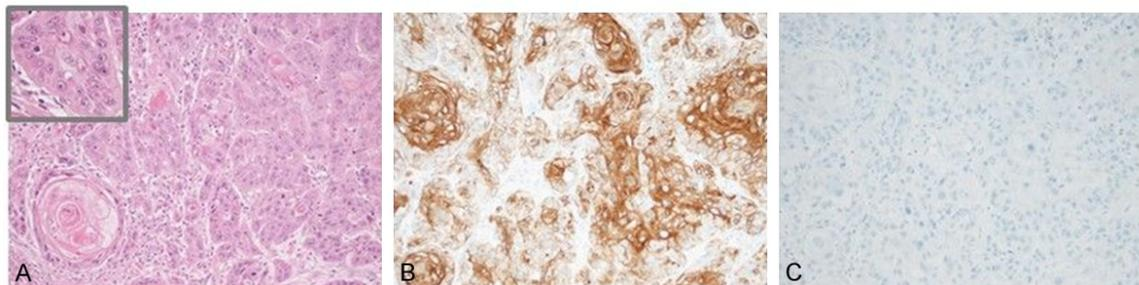

**Figure 2.** Histopathological examination of the tongue SCC. (A) H&E staining (original magnification,  $\times 200$ , inset  $\times 400$ ); (B) CK17 staining (original magnification,  $\times 200$ ); (C) CK10/13 staining (original magnification,  $\times 200$ ). Inset large magnification in (A) indicates the tumor cells have large nuclei with prominent nucleoli. The specimen of tongue SCC was stained strongly positive for CK17, and negative for CK10/13 and CK10.



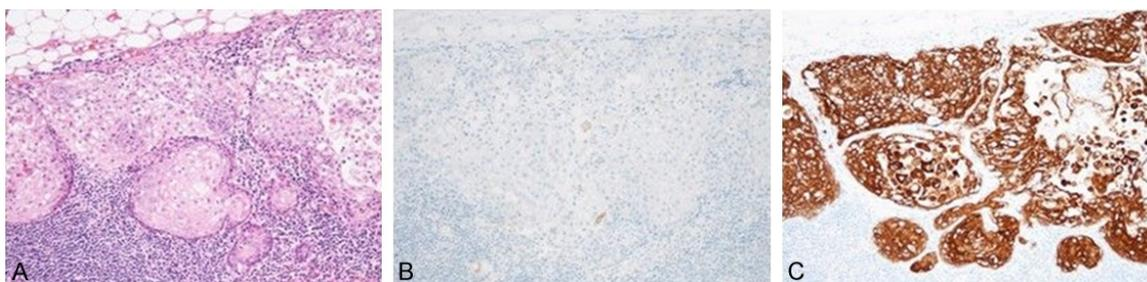

**Figure 3.** Histopathological examination of the level III lymph node showed a small epithelial lesion on the surface of the node. A. Hematoxylin and eosin staining (original magnification,  $\times 200$ ); B. CK17 staining (original magnification,  $\times 200$ ); C. CK10/13 staining (original magnification,  $\times 200$ ). The specimen of BI in the lymph node was stained positively for CK10/13, and negative for CK17. As a result of negative staining for CK10, positive CK10/13 staining suggested the expression of CK13.

nodes obtained from the dissection specimen were pathologically negative for metastasis, although one benign epithelial lesion was detected in a level III lymph node.

Macroscopically, a central part of the dissected tongue sample had a tumor component that showed invasive characteristics. Microscopically, the tongue lesion was composed of atypical squamous epithelium that showed nuclear enlargement and irregular nuclear morphology, as well as invasive characteristics. Therefore, the tumor was diagnosed as primary SCC of the tongue (Intermediate grade: refer to National Cancer Institute, "Tumor Grade", accessed 18 November, 2015). No invasion to adjacent structures was identified. The epithelial lesion in the level III lymph node was histologically different from the primary lesion because it showed neither strong nuclear atypia nor nuclear enlargement. Therefore, the lesion was suspected of being a BI. Immunohistochemical examination of the primary tumor tissue and

the level III lymph node lesion is summarized in **Table 2**, and representative histological and immunohistological findings are shown in **Figures 2** and **3**. There was no significant difference in Ki67 index between the primary tumor and level III lymph node lesion (**Table 2**). The staining patterns of cytokeratin (CK) 10/13, which meant the antibody could react with both CK10 and CK13, and CK17 were inverted between the primary tumor and lymph node lesion (**Figures 2** and **3**), while the staining patterns of CK10 and p63 were the same. As a result of negative staining of CK10-specific antibody in the primary tumor and lymph node lesion, we concluded that the molecule stained by CK10/13 antibody would be CK13. Therefore, we finally diagnosed the lymph node lesion as a BI. As a result of partial staining of low molecular weight cytokeratin antibody CAM 5.2 and partial glandular pattern in the BI, as well as p63-positive squamous epithelium, we suggest that the BI was a glandular epithelial inclusion with squamous metaplasia.

## Benign epithelial inclusion in lymph node

### Discussion

This case illustrates two important clinical issues. First, BIs are rare. We searched PubMed and Google Scholar and found no reports between 1897 and 2015 of BIs comprising squamous metaplasia and small glandular elements in the regional lymph nodes of patients with head and neck cancer. Five types of BIs have been reported in the cervical region. Salivary and thyroid tissue inclusions have been widely reported [7, 19]. In contrast, there are few reports of squamous-type lesions in the cervical region. Among those, there are three reports of squamous metaplasia of glandular BIs [8, 20, 21]; however, the inclusions reported were not associated with head and neck cancer. Why are there so few case reports of squamous-type BIs? We believe that most of them were reported as lymphoepithelial cysts (LECs). Some authors have hypothesized that LECs may arise from BIs [22-27]. Furthermore, cases of pathological cystic lesions in BIs have been reported [16, 19, 20, 28-30]. The sites of LECs were similar to those of cervical lymph nodes [31]. Therefore, we speculate that, to date, LECs have been reported instead of squamous-type BIs. The origin of BIs is not well understood, although Ioachim and Ratach [32] have reported several proposed theories, including transportation to detached epithelial cells as a type of benign metastasis, developmental heterotopia, and metaplasia of local multipotential cells. We believe that the origin of BIs is associated with cancer metastasis, in accordance with the following three theories. (1) BIs tend to be concomitant with metastasis of the same lymph node area [16, 33-36], and two lesions, that is, BI and cancer can be found in one lymph node [16, 36]. (2) BIs may be more commonly encountered in sentinel lymph nodes than in the remaining nonsentinel nodes [36]. (3) No BIs were found in an autopsy study of 3,904 lymph nodes obtained from dissection of 160 axillary lymph nodes in 80 patients without breast cancer [37]. The aim of that study was to determine the incidence of BIs in axillary lymph nodes, because false-positive diagnosis of metastases leads to incorrect tumor staging and inadequate adjuvant therapy.

Second, we diagnosed the BI clearly by additional immunohistochemical staining for CK13

and CK17. The occurrence rate of BIs in the head and neck region varies in the different reports between 0.3% and 10% [11, 13, 15]. BIs are incidentally found during neck dissection, sentinel lymph node biopsy, or lymphoidectomy. Most cases of BIs were found in routine hematoxylin and eosin (H&E)-stained sections. Fellegara et al. suggest that the BI features revealed by H&E staining remain the most useful criteria by which to make this diagnosis [28], however it is important to distinguish BIs from macro- or micrometastasis [16, 17]. Immunohistochemical studies may be helpful in distinguishing metastases from BIs; however criteria for immunohistochemical diagnosis of BIs have not been established. Kitamura et al. [38] have reported that combined CK13/CK17 staining is a suitable marker of malignant transformation of oral disease. They reported that the percentage of CK17-positive cases increased gradually in accordance with dysplastic leukoplakia and oral SCC, while the percentage of CK13-positive cases declined gradually [38]. In our case, the BI in the lymph node was stained with a CK13-positive/CK17-negative pattern. In contrast, the tongue SCC was stained with a CK13-negative/CK17-positive pattern.

The clinical and radiological features of BIs are controversial. In our case, the BI showed lymphadenopathy suspicious of metastasis without hypermetabolic lesions on FDG-PET. BIs with lymphadenopathy have been described previously [9, 16, 20, 33, 39]; however, there are few reports of the radiological findings of BIs [4, 5]. BIs are often a potential pitfall for clinicians and pathologists. Misdiagnosis can result in inaccurate staging of a known tumor or excess searching for an occult primary tumor [14]. Polymerase chain reaction likely generates a positive signal and leads to a false-positive diagnosis of metastatic disease [37, 40].

In conclusion, when clinicians encounter suggestive BIs in regional lymph nodes in patients with SCC, the staining pattern of CK13 and CK17 is an effective tool to distinguish BIs from metastases. BIs can arise in the regional lymph nodes of patients with cancer, and in head and neck cancer they may be misdiagnosed as metastases. Further studies should establish a new protocol for histopathological staining for CK13 and CK17 in lymph nodes dissected from patients with cancer to detect hidden BIs,

## Benign epithelial inclusion in lymph node

which may be more frequent than previously thought.

### Acknowledgements

We thank all medical staff of the University Hospital of the Ryukyus who contributed to the treatment and care of the present patient.

### Disclosure of conflict of interest

None.

**Address correspondence to:** Akira Arasaki, Department of Oral and Maxillofacial Functional Rehabilitation Graduate School of Medicine, University of The Ryukyus, 207 Uehara, Nishihara, Okinawa 903-0215, Japan. Tel: +81 98 895 1192; Fax: +81 98 895 1431; E-mail: arasaki@med.u-ryukyuu.ac.jp

### References

- [1] Reis E. Eine neue operationsmethode des uteruscarcinoms. *Z Geburtshilfe Gynaekol* 1897; 37: 518-532.
- [2] Pantanowitz L and Upton MP. Benign axillary lymph node inclusions. *Breast J* 2003; 9: 56-57.
- [3] Goyal M, Goliwale FM and Deodhar KK. Benign nevus inclusions in a node with primary squamous carcinoma of tongue. *J Postgrad Med* 2008; 54: 230-231.
- [4] Peng L, Shen Q, Liu X, Wang J, Shi S, Yu B and Zhou X. Diffuse hyperplastic mesothelial cells in multiple lymph nodes: case report with review of the literature. *Int J Clin Exp Pathol* 2013; 6: 926-931.
- [5] Lewis AL, Truong LD, Cagle P and Zhai QJ. Benign salivary gland tissue inclusion in a pulmonary hilar lymph node from a patient with invasive well-differentiated adenocarcinoma of the lung: a potential misinterpretation for the staging of carcinoma. *Int J Surg Pathol* 2011; 19: 382-385.
- [6] Cohn DE, Folpe AL, Gown AM and Goff BA. Mesothelial pelvic lymph node inclusions mimicking metastatic thyroid carcinoma. *Gynecol Oncol* 1998; 68: 210-213.
- [7] Meyer JS and Steinberg LS. Microscopically benign thyroid follicles in cervical lymph nodes. Serial section study of lymph node inclusions and entire thyroid gland in 5 cases. *Cancer* 1969; 24: 302-311.
- [8] Sarioglu S, Pabuçcuoglu U, Ecevit C, Ceryan K, Paksoy S and Ada E. Sialometaplasia arising in the ectopic salivary gland ductal inclusions of multiple intraparotid lymph nodes. *J Clin Pathol* 2004; 57: 1335-1337.
- [9] Veras E, Sturgis EM and Luna MA. Heterotopic parathyroid inclusion in a cervical lymph node. *Head Neck* 2007; 29: 1160-1163.
- [10] Woolgar J and Triantafyllou A. Neck dissections: a practical guide for the reporting histopathologist. *Curr Diagn Pathol* 2007; 13: 499-511.
- [11] Ansari-Lari MA and Westra WH. The prevalence and significance of clinically unsuspected neoplasms in cervical lymph nodes. *Head Neck* 2003; 25: 841-847.
- [12] Longo S. Benign lymph node inclusions. *Hum Pathol* 1976; 7: 349-354.
- [13] Miranda R, Khoury JD and Medeiros LJ. Epithelial Inclusions in Lymph Nodes. *Atlas of Lymph Node Pathology*. Springer; 2013. pp. 487-488.
- [14] Gricoureff G. Epithelial inclusions in the lymph nodes. Diagnostic, histogenetic, and prognostic problems. *Diagn Gynecol Obstet* 1982; 4: 285-293.
- [15] León X, Sancho FJ, García J, Sañudo JR, Orús C and Quer M. Incidence and significance of clinically unsuspected thyroid tissue in lymph nodes found during neck dissection in head and neck carcinoma patients. *Laryngoscope* 2005; 115: 470-474.
- [16] Fisher CJ, Hill S and Millis RR. Benign lymph node inclusions mimicking metastatic carcinoma. *J Clin Pathol* 1994; 47: 245-247.
- [17] Douglas-Jones AG. Benign lymph node inclusions mimicking metastatic carcinoma. *J Clin Pathol* 1994; 47: 868-869.
- [18] Matsubara R, Kawano S, Chikui T, Kiyosue T, Goto Y, Hirano M, Jinno T, Nagata T, Oobu K, Abe K and Nakamura S. Clinical significance of combined assessment of the maximum standardized uptake value of F-18 FDG PET with nodal size in the diagnosis of cervical lymph node metastasis of oral squamous cell carcinoma. *Acad Radiol* 2012; 19: 708-717.
- [19] Bernier JL and Bhaskar SN. Lymphoepithelial lesions of salivary glands; histogenesis and classification based on 186 cases. *Cancer* 1958; 11: 1156-1179.
- [20] Zhang C, Sung CJ, Gass J, Lawrence WD and DeLellis RA. Squamous inclusion cyst with evidence of focal glandular differentiation in an axillary lymph node. *Histopathology* 2005; 47: 539-540.
- [21] Haroon S, Faridi N and Fatima S. Squamous inclusion cyst in a sentinel axillary lymph node associated with breast malignancy. *J Coll Physicians Surg Pak* 2012; 22: 50-52.
- [22] Hisaoka M, Haratake J, Horie A, Yasunami Y and Kimura T. Lymphoepithelial cyst of the pancreas in a 65-year-old man. *Hum Pathol* 1991; 22: 924-946.
- [23] Sako S, Isozaki H, Hara H, Tsutsumi A and Tanigawa N. Cystic lymphoepithelial lesions of

## Benign epithelial inclusion in lymph node

- the pancreas and peripancreatic region: report of two cases. *Surg Today* 1999; 29: 467-471.
- [24] Zheng Z, Molinari M, Sapp H, Jung SM, Wanless I and Huang WY. Benign epithelial inclusions in peripancreatic lymph nodes: a report of two cases and review of the literature. *Int J Surg Pathol* 2012; 20: 570-576.
- [25] Truong LD, Stewart MG, Hao H, Yutani C and Jordan PH. A comprehensive characterization of lymphoepithelial cyst associated with the pancreas. *Am J Surg* 1995; 170: 27-32.
- [26] Rosai J. *Ackerman's Surgical Pathology*. 8th edition. St. Louis: Mosby 1996.
- [27] Satoh D, Sadamori H, Yagi T and Fujiwara T. Enlarging lymphoepithelial cyst of the pancreas during 12 months of observation: report of a case. *Surg Today* 2015; 45: 101-104.
- [28] Fellegara G, Carcangiu ML and Rosai J. Benign epithelial inclusions in axillary lymph nodes: report of 18 cases and review of the literature. *Am J Surg Pathol* 2011; 35: 1123-1133.
- [29] Fraggetta F and Vasquez E. Epithelial inclusion in axillary lymph node associated with a breast carcinoma: report of a case with a review of the literature. *Pathol Res Pract* 1999; 195: 263-236.
- [30] Fisher CJ, Hill S and Millis RR. Benign lymph node inclusions mimicking metastatic carcinoma. *J Clin Pathol* 1994; 47: 245-247.
- [31] Bhaskar SN and Bernier JL. Histogenesis of branchial cysts; a report of 468 cases. *Am J Pathol* 1959; 35: 407-443.
- [32] Ioachim HL and Ratech H. *Epithelial Inclusions in Lymph Nodes*. Ioachim's Lymph Node Pathology, 4th edition. Philadelphia: Lippincott-Williams and Wilkins 2010. pp. 283-288.
- [33] Kloboves-Prevodnik V, Repse-Fokter A and Bracko M. Cytological features of benign mesothelial inclusions in lymph node: a case report of a patient presenting with cervical lymphadenopathy after *in vitro* fertilization. *Cytopathology* 2007; 18: 56-58.
- [34] Srinivasan B, Allan CP and Armes JE. Ductal carcinoma *in situ* arising in an epithelial inclusion within an axillary lymph node. *Pathology* 2007; 39: 268-269.
- [35] Sheahan P, Hafidh M, Toner M and Timon C. Unexpected findings in neck dissection for squamous cell carcinoma: incidence and implications. *Head Neck* 2005; 27: 28-35.
- [36] Maiorano E, Mazzarol GM, Pruneri G, Mastropasqua MG, Zurrida S, Orvieto E and Viale G. Ectopic breast tissue as a possible cause of false-positive axillary sentinel lymph node biopsies. *Am J Surg Pathol* 2003; 27: 513-518.
- [37] Iken S, Schmidt M, Braun C, Valentino A, Lehr HA and Schaefer SC. Absence of ectopic epithelial inclusions in 3,904 axillary lymph nodes examined in sentinel technique. *Breast Cancer Res Treat* 2012; 132: 621-624.
- [38] Kitamura R, Toyoshima T, Tanaka H, Kawano S, Kiyosue T, Matsubara R, Goto Y, Hirano M, Oobu K and Nakamura S. Association of cytokeratin 17 expression with differentiation in oral squamous cell carcinoma. *J Cancer Res Clin Oncol* 2012; 138: 1299-1310.
- [39] Paull G and Mosunjac M. Fine-needle aspiration biopsy and intraoperative cytologic smear findings in a case of benign mesothelial-cell inclusions involving a lymph node: case report and review of the literature. *Diagn Cytopathol* 2003; 29: 163-166.
- [40] Seethala RR. Current state of neck dissection in the United States. *Head Neck Pathol* 2009; 3: 238-245.
- [41] Biddle DA, Evans HL, Kemp BL, El-Naggar AK, Harvell JD, White WL, Iskandar SS and Prieto VG. Intraparenchymal nevus cell aggregates in lymph nodes: a possible diagnostic pitfall with malignant melanoma and carcinoma. *Am J Surg Pathol* 2003; 27: 673-681.
- [42] Yakoushina TV, Morotti RA, Strauchen JA and Unger PD. Renal benign epithelial nodal inclusions. *Ann Diagn Pathol* 2008; 12: 181-186.
- [43] Wu DC, Hirschowitz S and Natarajan S. Ectopic decidua of pelvic lymph nodes: a potential diagnostic pitfall. *Arch Pathol Lab Med* 2005; 129: e117-120.
- [44] Reich O, Tamussino K, Haas J and Winter R. Benign müllerian inclusions in pelvic and para-aortic lymph nodes. *Gynecol Oncol* 2000; 78: 242-244.
- [45] Moreira Leite KR, Sarkis AS and Camara-Lopes LH. Benign glandular inclusion in obturator lymph node of a man treated for prostate carcinoma. *Pathol Int* 2007; 57: 454-457.